a



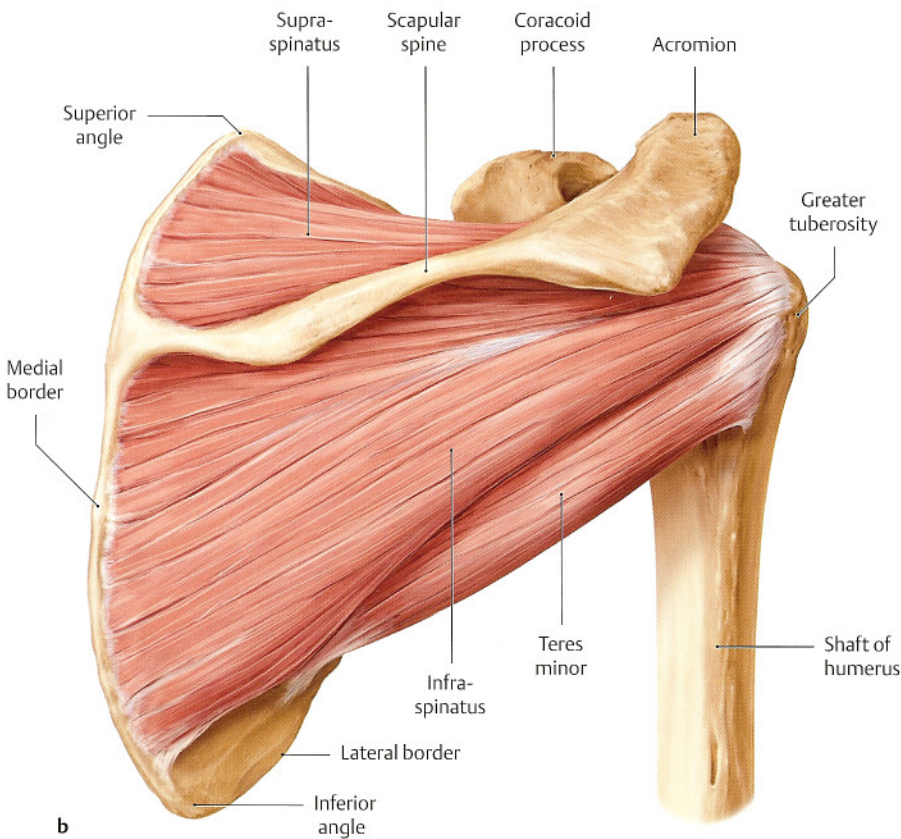

b



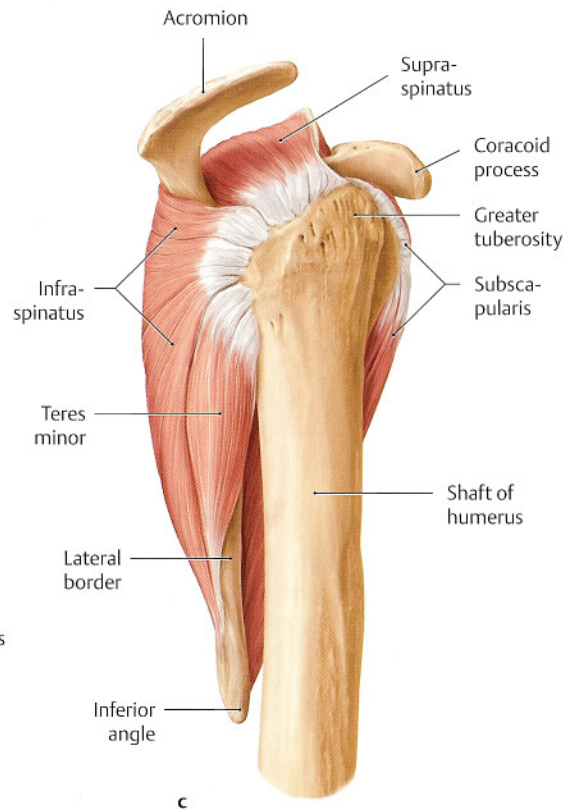

c

C Muscles of the rotator cuff: supraspinatus, infraspinatus, teres minor, and subscapularis
Right shoulder joint.

a Anterior view.
b Posterior view.
c Lateral view.